2025

KARNATAKA RADIOLOGY EDUCATION PROGRAM

SPOTTERS



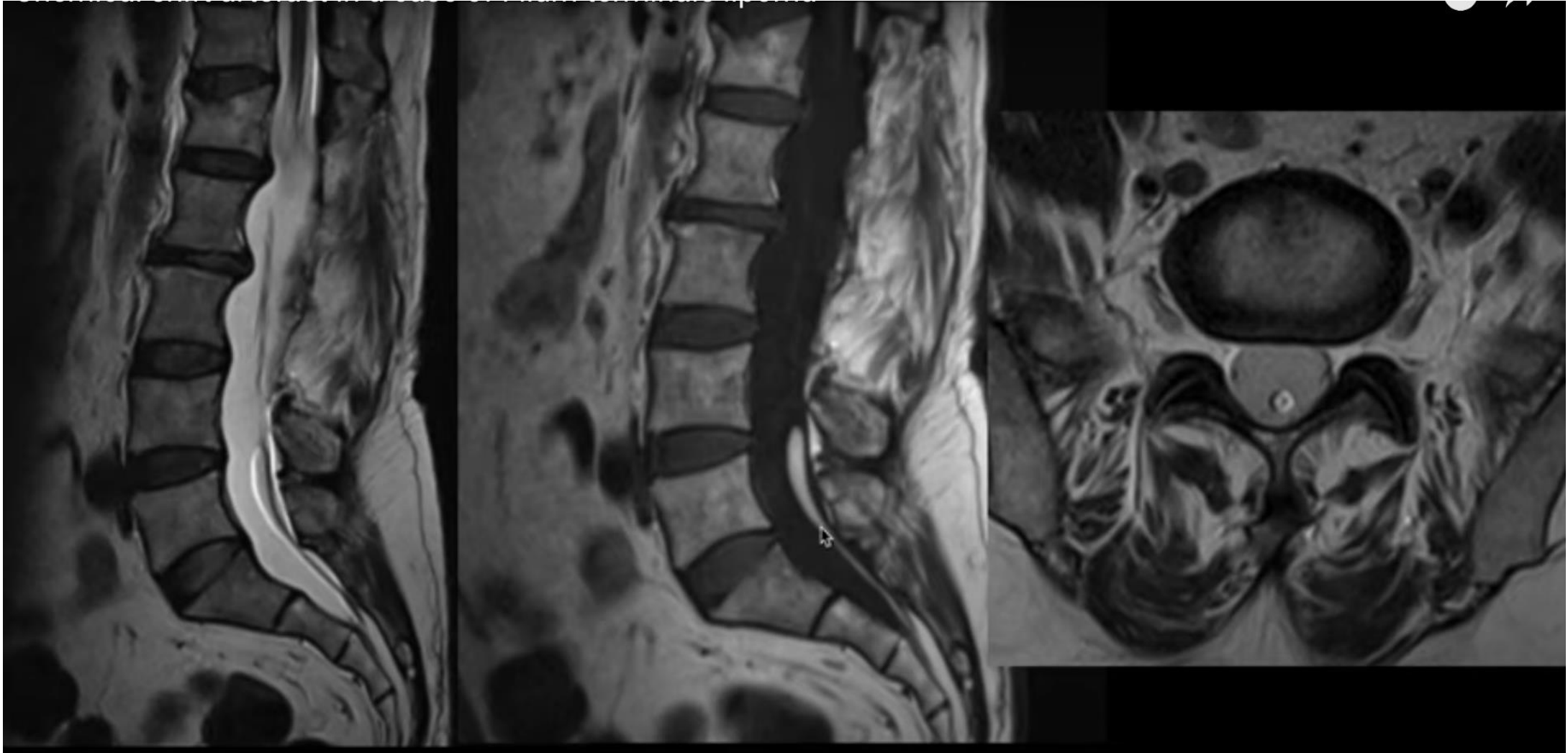

- Filum terminal lipoma
- Chemical shift artefact: At the interface of fluid and fat, one end will show bright signal and other end will show dark signal



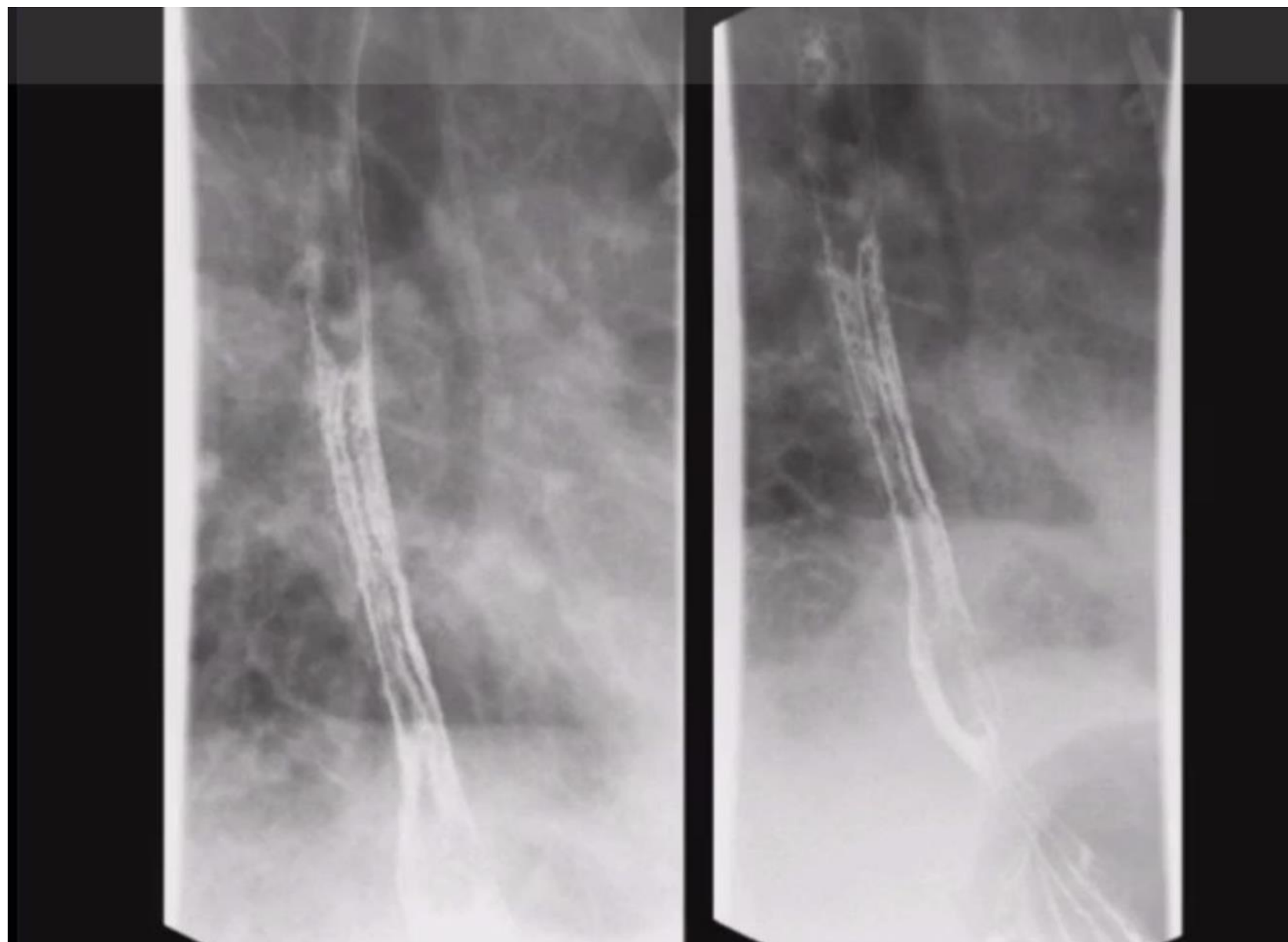

- Candidiasis
- DD: Glycogen acanthosis, elderly female with no symptoms



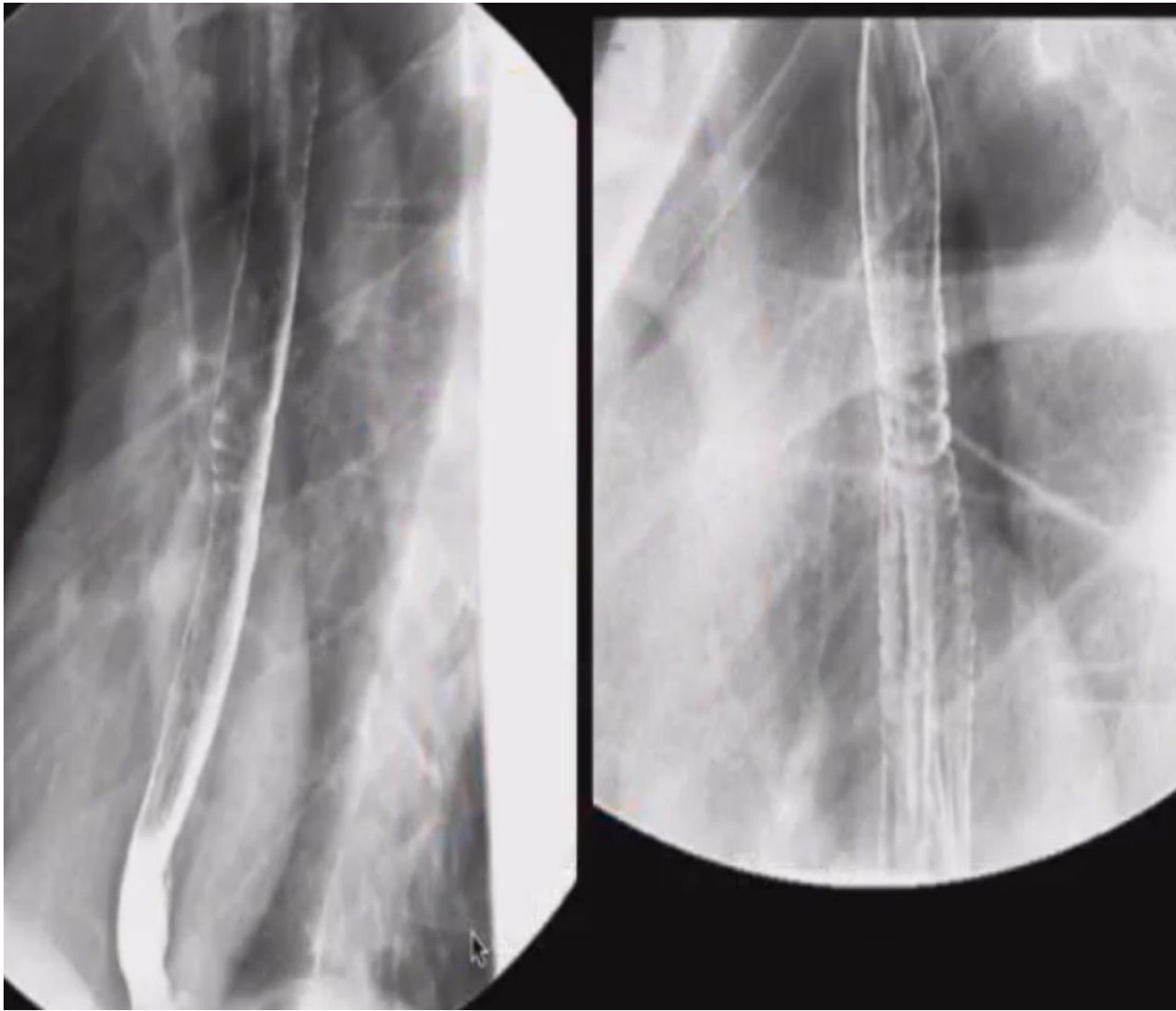

- Eosinophilic esophagitis



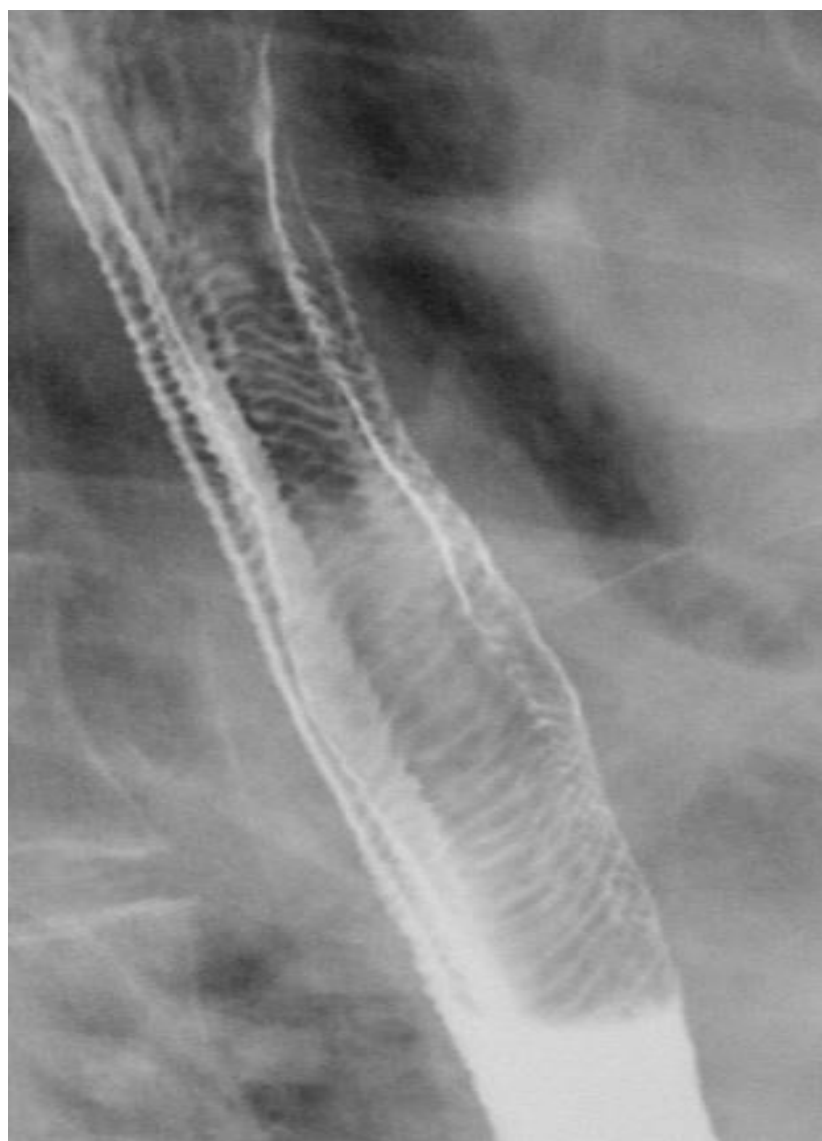

- Feline esophagus



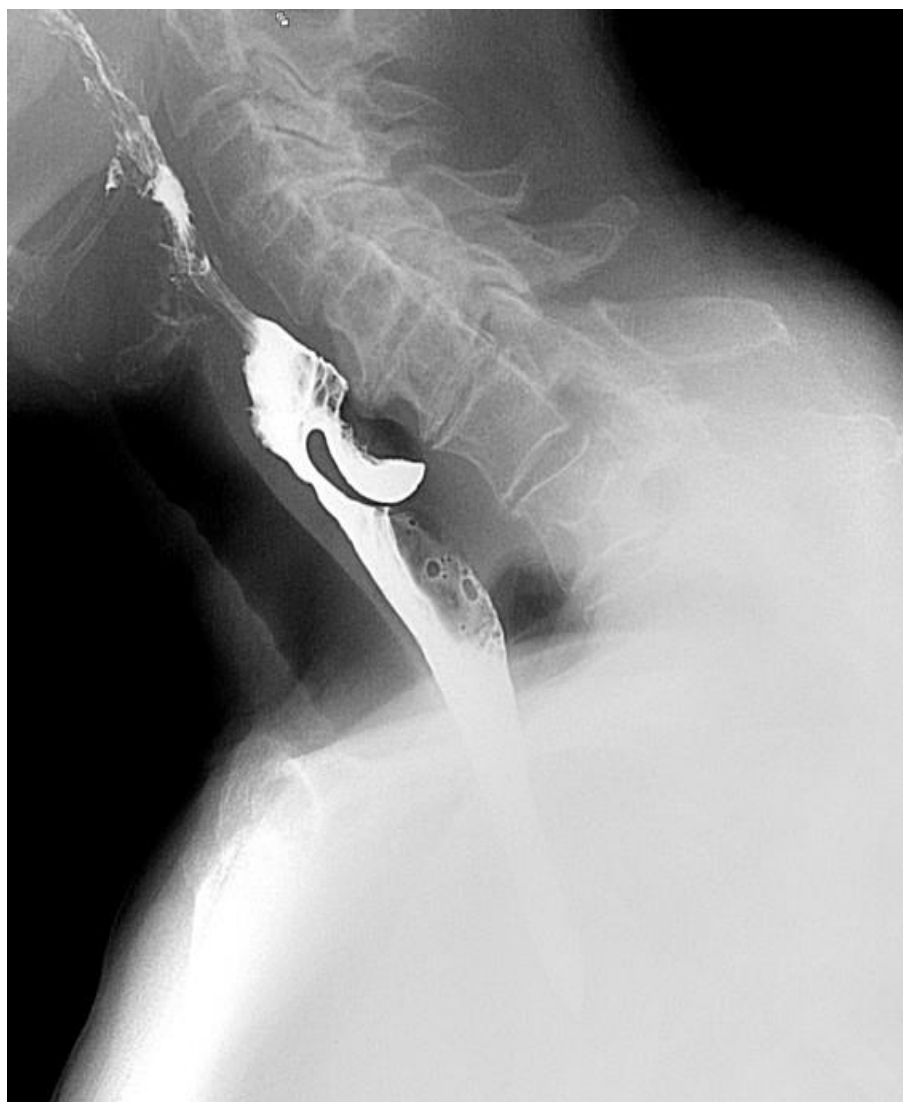

- Zenkers diverticulum



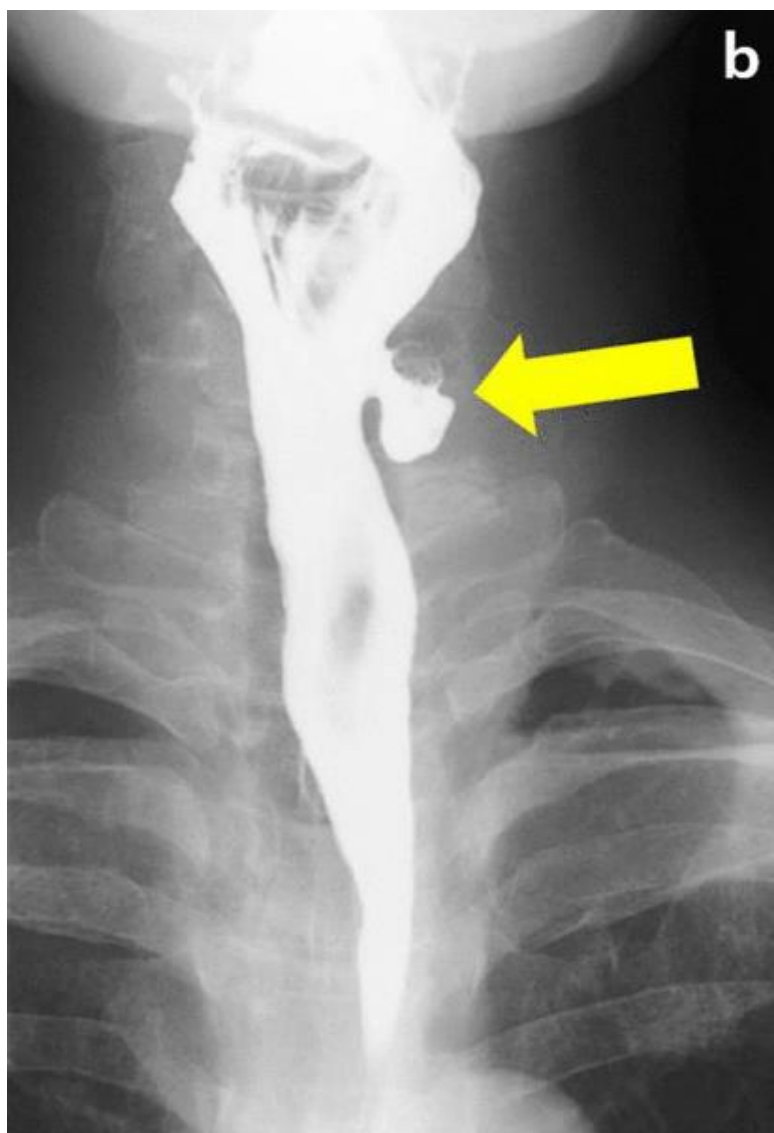

- Killian Jameson diverticulum



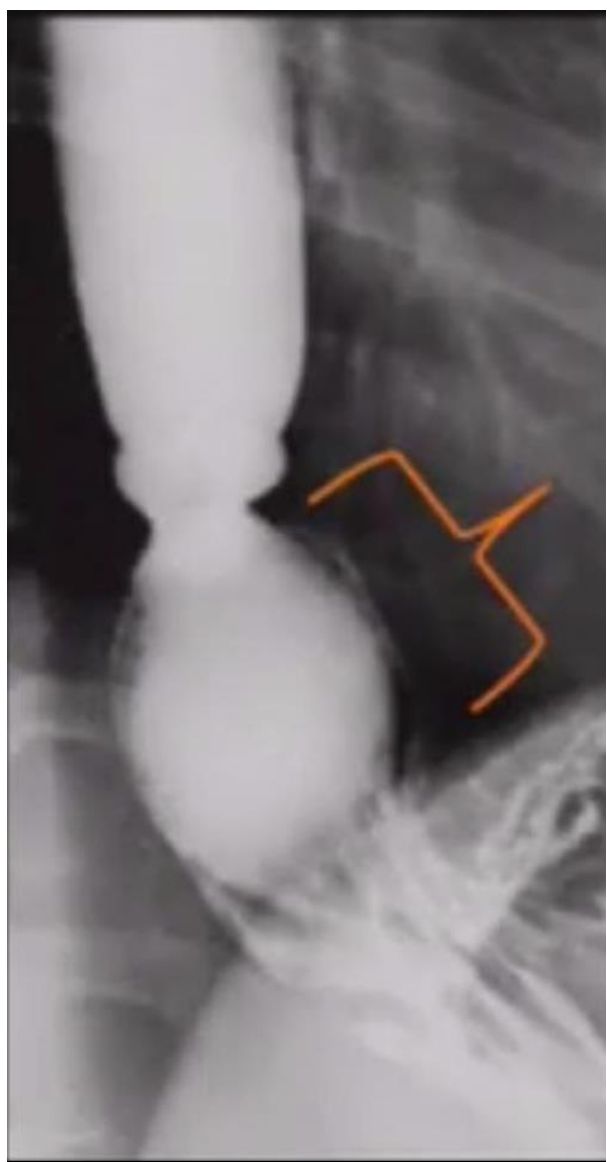

- Sliding hiatus hernia



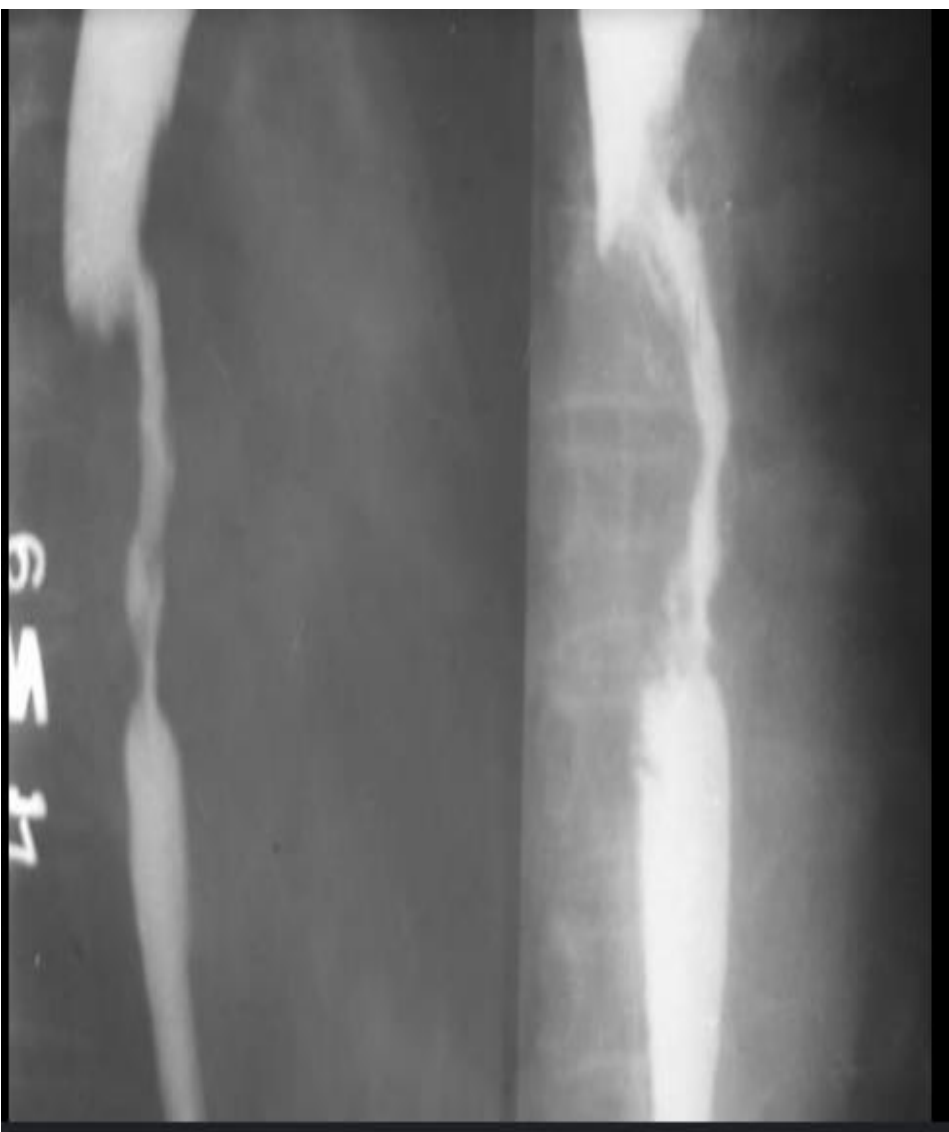

- CA esophagus



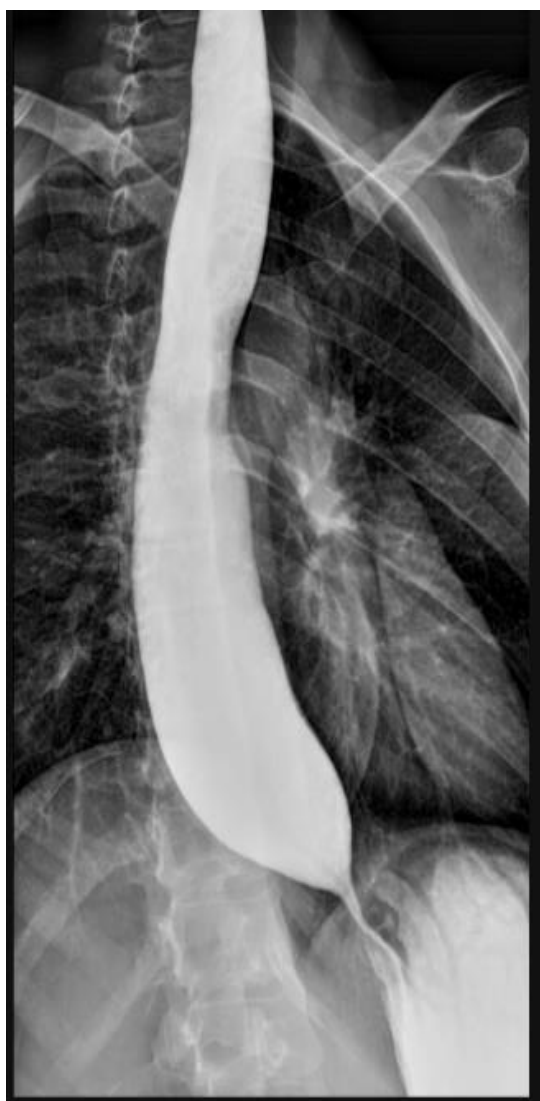

- Achalasia cardia